

Case Report:

Guess What: Chronic 13q14.3⁺/CD5[−]/CD23⁺ Lymphocytic Leukemia in Blood and t(11;14)(q13;q32)⁺/CD5⁺/CD23[−] Mantle Cell Lymphoma in Lymph Nodes!

Margarida Lima,^{1*} Luísa Pinto,² Maria Dos Anjos Teixeira,¹ Áurea Canelhas,³ Alexandra Mota,¹
José Manuel Cabeda,⁴ Cidália Silva,¹ Maria Luís Queirós,¹ Sónia Fonseca,¹ Ana Helena Santos,¹
Paulo Brochado,³ and Benvindo Justica¹

¹Service of Clinical Hematology, Hospital Geral de Santo António, Porto, Portugal

²Service of Medicine, Hospital S. Gonçalo de Amarante, Amarante, Portugal

³Service of Pathology, Hospital Geral de Santo António, Porto, Portugal

⁴Unit of Molecular Biology, Hospital Geral de Santo António, Porto, Portugal

We report a case of a patient with two B-cell lymphoproliferative disorders: CD5[−]/CD23⁺ B-cell chronic lymphocytic leukemia and CD5⁺/CD23[−] mantle cell lymphoma. These disorders were diagnosed simultaneously based on flow cytometry, immunohistochemistry, fluorescence in situ hybridization, and polymerase chain reaction–based molecular studies. The B-cell lymphocytic leukemia clone predominated in the blood and bone marrow, whereas the mantle cell clone predominated in lymph nodes. Cytometry Part B (Clin. Cytometry) 51B:41–44, 2003. © 2002 Wiley-Liss, Inc.

Key terms: leukemia; lymphoma; flow cytometry; fluorescence in situ hybridization; B cells; biclonal; mantle cell; chronic lymphocytic leukemia; t(11;14); 13q

Over recent years, the recognition that lymphoproliferative disorders (LPDs) comprise distinct clinicopathologic entities defined by a combination of morphologic, immunophenotypic, and genetic features and the availability of specific therapies for certain of these tumors make accurate diagnosis imperative. In most cases, detailed immunophenotypic analysis of the leukemia/lymphoma cells contributes to a specific classification. In fact, the pattern of reactivity for CD20, CD23, CD79b, FMC7, surface immunoglobulins (Igs), and adhesion molecules proved to be of great help in distinguish between small lymphocytic lymphoma/chronic lymphocytic leukemia (CLL) and mantle cell lymphoma (MCL) (1–5). Moreover, techniques based on polymerase chain reaction (PCR) and fluorescence in situ hybridization (FISH) to detect specific molecular and chromosomal abnormalities (6,7) and the use of antibodies against novel fusion proteins (8,9) greatly improved the ability to detect specific genetic abnormalities. For instance, the chromosomal translocation (11;14)(q13;q32) that fuses the IGH and CCND1 genes and leads to cyclin D1 overexpression has been identified as the genetic hallmark of MCL (10). Although an equivalent genetic marker has not been found for B-CLL, numerical or structural chromosomal abnormalities are detected by conventional cytogenetics or FISH analysis

in 50% of B-CLL cases, the most common changes being the trisomy 12 and the structural abnormalities of 13q, 11q, 6q, 14q, and 17p (11,12). Karyotypic analysis and FISH- and PCR-based molecular studies may be helpful in clarifying the diagnosis especially when the B-cell LPD is difficult to classify based on clinical, morphologic, and phenotypic grounds such as in establishing the differential diagnosis between an MCL and a morphologically atypical B-CLL (13–15) and in identifying B-CLL forms with specific chromosomal abnormalities with prognostic significance (11,16)

We report a case of a patient in whom a CD5[−]/CD23⁺ B-CLL and CD5⁺/CD23[−] MCL were diagnosed simultaneously based on flow cytometry and FISH- and PCR-based molecular studies. Aside from the rarity of a true CD5[−]/CD23⁺ B-CLL, to the best of our knowledge, this is the

*Correspondence to: Margarida Lima, Unidade de Citometria, Serviço de Hematologia, Hospital Geral de Santo António, Rua D Manuel II, s/n, 4099-001 Porto, Portugal

E-mail: mmc.lima@clix.pt

Received 8 May 2002; Accepted 29 August 2002

Published online in Wiley InterScience (www.interscience.wiley.com). DOI: 10.1002/cyto.b.10005

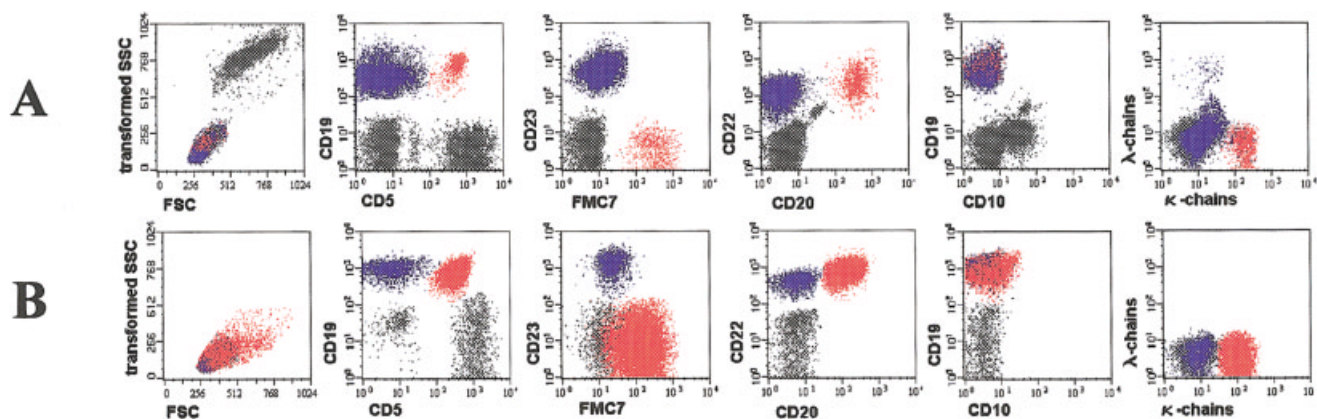

FIG. 1. Dot plots showing the main immunophenotyping characteristics of peripheral blood (A) and lymph node (B) B cells. CD19⁺/CD5⁻ B lymphocytes are represented as blue dots and CD19⁺/CD5⁺ B lymphocytes are represented as red dots. Gray dots represent CD19⁻ white blood cells. Flow cytometric studies were performed by using a method of staining and washing lysates (FACS lysing solution, Becton Dickinson, San Jose, CA) and four-color staining that combined allophycocyanin-conjugated anti-CD19 and phycoerythrin-cyanine 5 conjugated anti-CD5 with a large panel of other phycoerythrin and fluorescein isothiocyanate conjugated monoclonal antibodies directed against other markers combined as follows: FMC7/CD23, CD20/CD22, CD10/CD38, CD103/CD25, CD21/CD79b, CD11a/HLA-DR, κ/λ chains. Other specific combinations were used whenever necessary to better discriminate the B-cell populations. Data acquisition was carried out in a FACScalibur flow cytometer equipped with a 488-nm argon laser and a 635-nm red-diode laser (Becton Dickinson). For data analysis, Paint-a-Gate PRO software (Becton Dickinson) was used. FSC, forward scatter; SSC, side scatter.

first report documenting the simultaneous diagnosis of a B-CLL and an MCL.

CASE REPORT

An 86-year-old man was evaluated at the Hematology Department of the Hospital Geral de Santo António (Porto, Portugal) for persistent, absolute lymphocytosis and adenomegalies. White blood cell count was $16.4 \times 10^9/\text{liter}$ (neutrophils, 22%; lymphocytes, 74%), hemoglobin was 9.1 g/dl, and platelet count was $201 \times 10^9/\text{liter}$. The physical examination revealed multiple cervical, axillary, and inguinal adenomegalies and hepatomegaly.

The peripheral blood (PB) smear showed a marked predominance of small lymphocytes with clumped chromatin and scarce cytoplasm and a small population (<15%) of large lymphoid cells with less condensed chromatin, frequently with a visible nucleoli and a more abundant, sometimes basophilic, cytoplasm. Gumprecht's shadows also were present. Flow cytometry-based immunophenotyping of PB lymphocytes revealed two populations of phenotypically abnormal B cells (Fig. 1A). The first one, comprising 90% of B cells, consisted of CD19⁺, CD22^{low}, CD23^{high}, CD25^{low}, FMC7⁻, CD5⁻, CD10⁻, CD11a⁻, CD11c⁻, CD20⁻, CD38⁻, CD79b⁻, CD103⁻, and surface and cytoplasmic Ig⁻. The second population, comprising only 10% of B cells, consisted of CD19⁺, CD20^{high}, CD22^{high}, CD25^{low}, CD38^{low}, CD79b⁺, FMC7⁺, CD5⁺, CD10⁻, CD11a⁺, CD11c⁻, CD23⁻, CD103⁻, and surface Ig^{high} (IgM, κ). A few (<1%) residual polyclonal B cells were also present. FISH analysis showed the (11;14) translocation in only 9% of PB lymphocytes (Fig. 2A) and the 13q14.3 deletion in another 21% (Fig. 2B); trisomy 12 and the (14;18) translocation were not detected (data not shown).

On bone marrow smears, lymphocytes comprised 60% of the total cells counted, and immunophenotyping studies revealed that most (59%) were B cells consisting of CD19⁺/CD5⁻/CD23⁺/surface Ig⁻ (73%) and CD19⁺/CD5⁺/CD23⁻/ κ chains⁺ (27%), mature B lymphocytes, and a few residual CD19⁺/CD20⁻/CD38^{high}/CD10⁺/surface Ig⁻ B-cell precursors (<1%). The bone marrow trephine biopsy showed a mixed nodular and interstitial infiltration pattern consisting mainly of CD20⁻/CD5⁻/CD23⁺ small lymphocytes.

Flow cytometry of lymph node (LN) lymphocytes showed that most (90%) had a CD5⁺/CD23⁻/ κ ⁺ immunophenotype, whereas CD5⁻/CD23^{high}/Ig⁻ B cells comprised only 10% of LN lymphocytes (Fig. 1B). FISH analysis showed the t(11;14)(q13;q32) in 94% of LN cells (Fig. 2C). The LN histology was consistent with MCL, and immunohistochemical studies confirmed that most B-lymphoma cells expressed CD20 and CD5 and were negative for CD23; a few CD23⁺ B lymphocytes also were observed. PCR-based IgH rearrangement molecular studies confirmed that the B-cell clone found in the LN was different from the one that predominated in blood (Fig. 3).

DISCUSSION

An increasing number of cases of biclonal B-cell LPD have been reported in the past few years, likely a consequence of a more accurate laboratorian approach to diagnosis (17–20); in most of these cases, two different cell populations were detected by flow cytometry, and, unless they express different Ig light chains, additional studies are usually necessary to distinguish a true biclonal disease from phenotypic heterogeneity due to intraclonal diversity. Only a few cases in which two distinct B-cell popu-

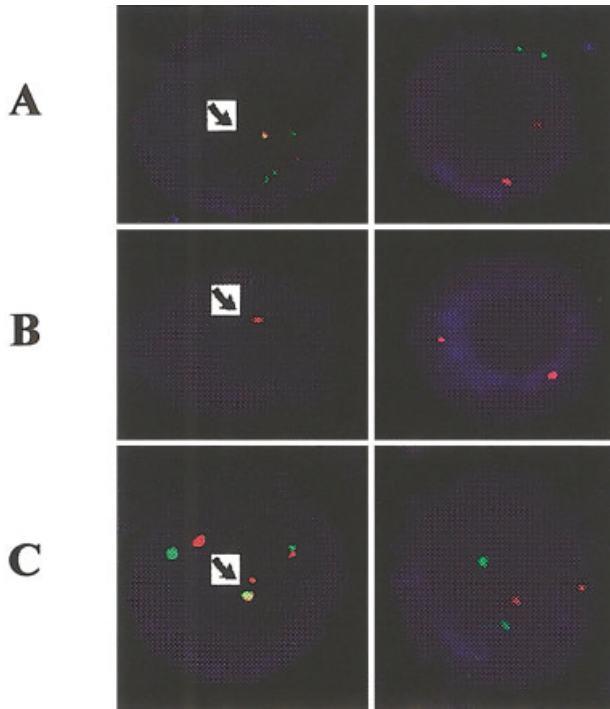

FIG. 2. Fluorescence in situ hybridization (FISH) images showing the t(11;14) translocation (**A**) and the 3q14.3 deletion (**B**) that were found in 9% and 24% of blood cells, respectively. **C** shows the t(11;14) translocation in most (94%) lymph node cells. The t(11;14) translocation is detected by the presence of a yellow FISH spot in the cells at the left parts of A and C, in addition to the normal red and green FISH spots observed in other cells from the same sample (right parts of A and C). The 3q14.3 deletion is demonstrated by the presence of one red FISH spot in the cell at the left part of B, in opposition to the two normal red FISH spots in other cells from the same sample (right part of B). Fluorescence hybridization studies were performed with the following DNA probes: IGH-specific BAC (covering the JH and first constant regions) and CCND1-specific probes to detect the IGH-CCND1 fusion gene associated with the t(11;14)(11q13;14q32) translocation (LSI IGH/CCND1); a D13S319 locus-specific probe to detect del(13q14.3) structural abnormalities (LSI D13S319).

lations have been identified fulfill the criteria for diagnosis of two different entities (21).

The rare biconal B-cell LPD described here requires further discussion concerning two points: the criteria for diagnosis of a CD5[−] B-CLL and its association with a CD5⁺ MCL.

Although expression of the CD5 antigen by neoplastic cells is considered an important criterion for diagnosis of B-CLL, published series have frequently included a number of "CD5[−] B-CLL" cases. A careful review of cases that had been classified as "CD5[−] B-CLL" showed that most had other unusual immunophenotypic features, including bright-surface Ig expression, bright CD20 expression, and absence of CD23 expression, and displayed an adhesion molecule profile resembling Non Hodgkin Lymphoma (NHL), suggesting that the majority of them represented NHL in the leukemic phase rather than CD5[−] B-CLL (22,23). Nonetheless, it is usually accepted that CD5[−] B-CLL, although rare, does exist. We are convinced that the present case is one of the very rare cases of CD5[−]

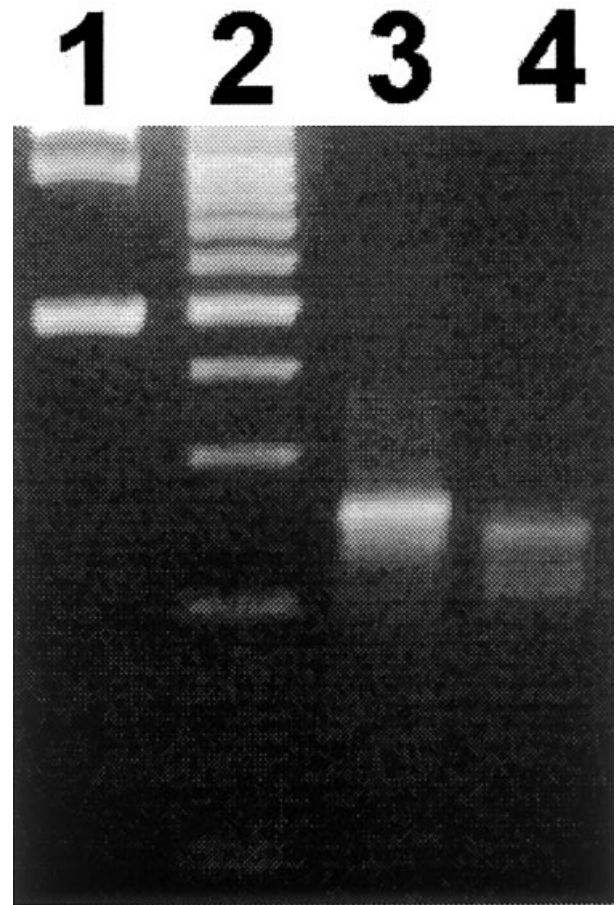

FIG. 3. Molecular identification of immunoglobulin H rearrangement clonality in samples of peripheral blood (**lane 3**) and lymph node (**lane 4**). **Lanes 1 and 2** show molecular weight markers (500-bp ladder in lane 1 and 100-bp ladder in lane 2). The lymph node was found to harbor a B-cell clone with a molecular weight different from that predominating in the peripheral blood. Molecular studies were performed with the B-Lymphoma Molecular Diagnostic Kit from MD-Master Diagnostica (Granada, Spain) as recommended by the manufacturer. Peripheral blood DNA was extracted by using a semi-automated procedure with the Nuclisens Extractor (Organon Technika Corporation, Durham, North Carolina); lymph node DNA was extracted with the Extracell Kit (Amplimedica spa-Bioline, Torino, Italy).

B-CLL because it met all the immunophenotypic criteria for the diagnosis of B-CLL except the expression of CD5 and the absence of 13q14.3 deletion, a structural abnormality commonly observed in B-CLL; moreover, the lymphocyte morphology was that usually observed in typical CD5⁺ B-CLL and the possibility of a CD10[−] follicular cell lymphoma was ruled out by immunophenotypic and FISH studies.

Concerning the characterization of the CD5⁺ B-cell population that accounted for only a minority of PB lymphocytes and predominated in LN, its characteristic CD5⁺, CD23[−], FMC7⁺, CD20^{high}, CD22^{high}, surface Ig^{high} immunophenotype strongly pointed to the diagnosis of an MCL and made improbable the diagnosis of a B-CLL, a CD5⁺ B-cell LPD that typically displays a CD23⁺, FMC7[−], CD20^{low}, CD22^{low}, and surface Ig^{low}

phenotype (4,24–26). FISH studies confirmed our suspicion by revealing the presence of the typical chromosomal abnormality t(11;14)(q13;q32).

To the best of our knowledge, this is the first case in which a rare form of 13q14.3⁺/CD5[−] B-CLL was associated with a typical t(11;14)(q13;q32)⁺/CD5⁺ MCL, with each LPD predominating in different compartments (blood/bone marrow and lymph nodes).

LITERATURE CITED

- Ginaldi L, De Martinis M, Matutes E, Farahat N, Morilla R, Catovsky D. Levels of expression of CD19 and CD20 in chronic B cell leukaemias. *J Clin Pathol* 1998;51:364–369.
- Cabezudo E, Carrara P, Morilla R, Matutes E. Quantitative analysis of CD79b, CD5 and CD19 in mature B-cell lymphoproliferative disorders. *Haematologica* 1999;84:413–418.
- Angelopoulou MK, Kontopidou FN, Pangalis GA. Adhesion molecules in B-chronic lymphoproliferative disorders. *Semin Hematol* 1999;36:178–197.
- McCarron KF, Hammel JP, Hsi ED. Usefulness of CD79b expression in the diagnosis of B-cell chronic lymphoproliferative disorders. *Am J Clin Pathol* 2000;113:805–813.
- Ahmad E, Garcia D, Davis BH. Clinical utility of CD23 and FMC7 antigen coexistent expression in B-cell lymphoproliferative disorder subclassification. *Cytometry* 2002;50:1–7.
- Macintyre EA, Delabesse E. Molecular approaches to the diagnosis and evaluation of lymphoid malignancies. *Semin Hematol* 1999;37:373–389.
- Bentz M, Stilgenbauer S, Lichter P, Dohner H. Interphase FISH in chronic lymphoproliferative disorders and comparative genomic hybridisation in the study of lymphomas. *Haematologica* 1999;84:102–106.
- Raible MD, Hsi ED, Alkan S. Bcl-6 protein expression by follicle center lymphomas. A marker for differentiating follicle center lymphomas from other low-grade lymphoproliferative disorders. *Am J Clin Pathol* 1999;112:101–107.
- Elnenaei MO, Jadayel DM, Matutes E, Morilla R, Owusu-Ankomah K, Atkinson S, Titley I, Mandala EM, Catovsky D. Cyclin D1 by flow cytometry as a useful tool in the diagnosis of B-cell malignancies. *Leuk Res* 2001;25:115–123.
- Campo E, Raffeld M, Jaffe ES. Mantle-cell lymphoma. *Semin Hematol* 1999;36:115–127.
- Dierlamm J, Michaux L, Criel A, Wlodarska I, Van den Berghe H, Hossfeld DK. Genetic abnormalities in chronic lymphocytic leukemia and their clinical and prognostic implications. *Cancer Genet Cytogenet* 1997;94:27–35.
- Stilgenbauer S, Dohner K, Bentz M, Lichter P, Dohner H. Molecular cytogenetic analysis of B-cell chronic lymphocytic leukemia. *Ann Hematol* 1998;76:101–110.
- Matutes E, Oscier D, Garcia-Marco J, Ellis J, Copplestone A, Gillingham R, Hamblin T, Lens D, Swansbury GJ, Catovsky D. Trisomy 12 defines a group of CLL with atypical morphology: correlation between cytogenetic, clinical and laboratory features in 544 patients. *Br J Haematol* 1996;92:382–388.
- Matutes E, Carrara P, Coignet L, Brito-Babapulle V, Villamor N, Wotherspoon A, Catovsky D. FISH analysis for BCL-1 rearrangements and trisomy 12 helps the diagnosis of atypical B cell leukaemias. *Leukemia* 1999;13:1721–1726.
- Schlette E, Bueso-Ramos C, Giles F, Glassman A, Hayes K, Medeiros LJ. Mature B-cell leukemias with more than 55% prolymphocytes. A heterogeneous group that includes an unusual variant of mantle cell lymphoma. *Am J Clin Pathol* 2001;115:571–581.
- Dohner H, Stilgenbauer S, James MR, Benner A, Weigluni T, Bentz M, Fischer K, Hunstein W, Lichter P. 11q deletions identify a new subset of B-cell chronic lymphocytic leukemia characterized by extensive nodal involvement and inferior prognosis. *Blood* 1997;89:2516–2522.
- Wong KF, So CC. Biclinal B-cell chronic lymphocytic leukemia with inv(14)(q11q32). *Cancer Genet Cytogenet* 1997;94:135–137.
- Gonzalez-Campos J, Rios-Herranz E, De Blas-Orlando JM, Martin-Noya A, Parody-Ruiz-Berdejo R, Rodriguez-Fernandez JM. Chronic lymphocytic leukemia with two cellular populations: a biphenotypic or biclinal disease. *Ann Hematol* 1997;74:243–246.
- Siebert JD, Mulvaney DA, Vukov AM, Knost JA, King DE, Craig FE. Utility of flow cytometry in subtyping composite and sequential lymphoma. *J Clin Lab* 1999;13:199–204.
- Hsi ED, Hoeltge G, Tubbs RR. Biclinal chronic lymphocytic leukemia. *Am J Clin Pathol* 2000;113:798–804.
- Diaz-Pavon JR, Pugh W, Cabanillas F. Simultaneous presentation of hairy cell leukemia and follicular small cleaved cell lymphoma in a patient with previous diagnosis of renal cell carcinoma. *Hematol Oncol* 1995;13:63–67.
- Huang JC, Finn WG, Goolsby CL, Variakojis D, Peterson LC. CD5[−] small B-cell leukemias are rarely classifiable as chronic lymphocytic leukemia. *Am J Clin Pathol* 1999;111:123–130.
- Finn WG, Singleton TP, Schnitzer B, Ross CW, Stoolman LM. Adhesion molecule expression in CD5-negative/CD10-negative chronic B-cell leukemias: comparison with non-Hodgkin's lymphomas and CD5-positive B-cell chronic lymphocytic leukemia. *Hum Pathol* 2001;32:66–73.
- Kilo MN, Dorfman DM. The utility of flow cytometric immunophenotypic analysis in the distinction of small lymphocytic lymphoma/chronic lymphocytic leukemia from mantle cell lymphoma. *Am J Clin Pathol* 1996;105:451–457.
- Lydyard PM, Jewell AP, Jamin C, Youinou PY. CD5 B cells and B-cell malignancies. *Curr Opin Hematol* 1999;6:30–36.
- Deneys V, Michaux L, Leveugle P, Mazzon AM, Gillis E, Ferrant A, Scheiff JM, De Bruyere M. Atypical lymphocytic leukemia and mantle cell lymphoma immunologically very close: flow cytometric distinction by the use of CD20 and CD54 expression. *Leukemia* 2001;15:1458–1465.