

Hemangioma of the Internal Auditory Canal and PHACES Syndrome: A Rare Finding in a Rare Syndrome

Mariline Santos, MD¹, Gonçalo J. Mendes, MD¹, Ana N. Pinto, MD¹, Miguel B. Coutinho, MD¹, and Cecília A. Sousa, MD¹

Ear, Nose & Throat Journal

2019, Vol. 98(5) 271–272

© The Author(s) 2019

Article reuse guidelines:

sagepub.com/journals-permissions

DOI: 10.1177/0145561319825667

journals.sagepub.com/home/ear



PHACES syndrome represents a rare congenital anomaly with a broad spectrum of clinical manifestations. The etiology remains unclear but it occurs in approximately 2.0% of patients with facial hemangiomas.¹ PHACES syndrome is characterized by the presence of segmental facial hemangioma of infancy (H) accompanied by at least one of the following extracutaneous manifestations: posterior fossa malformation (P), arteriovenous malformation (A), cardiovascular anomaly (C), eye abnormality (E), or ventral defect including sterna clefting or supraumbilical raphe (S).²

The most common otolaryngological manifestations seen in the children with PHACES syndrome are hemangiomas involvement of tympanic membrane, narrowed nares with functional nasal obstruction, hemangiomas involvement of oral or pharyngeal mucosa, and airway hemangioma.²

We present a case of PHACES syndrome that has been seen in our department. Large cervicofacial hemangioma, posterior fossa malformations, and hemangioma in the internal auditory canal (IAC) were found in this patient.

In 2012, a 1-year-old girl presented with large cervicofacial hemangioma since birth with no symptoms or signs of stridor, dysphagia, nasal obstruction, or hearing loss. There was no significant prenatal, birth, or postnatal history or any family history of hearing loss. On physical examination, the external auditory canals and tympanic membranes were normal. No hemangioma was found by laryngoscopy. A computed tomography scan of the neck was performed, showing a cervicofacial hemangioma (30 × 35 × 50 mm) on the right (Figure 1A). Magnetic resonance (MR) imaging and MR angiography were obtained (Figure 1B) to identify associated intracranial anomalies, which included a posterior fossa arachnoid cyst, a dysmorphic cerebellum, and an enhancing mass (5.4 mm largest diameter) within the right IAC consistent with hemangioma (Figure 2A and B). Although our patient had passed her newborn hearing screen, the patient was screened by otoacoustic emissions, and due to extension of hemangioma within the IAC, an auditory brain stem response was obtained and

revealed normal and symmetric interpeak intervals and peak latencies increased in the right ear.

The infant was treated with propranolol and had significant regression of the cervicofacial hemangioma (Figure 3) with slight reduction in the hemangioma of the IAC. During the last 3 years, the patient has continued under regular follow-up and is thriving well with no speech delay or other relevant symptoms.

Vascular lesions of the IAC are extremely rare³ but it should be considered in any infant with a large, segmental, facial hemangioma. Observation has been recommended as the primary

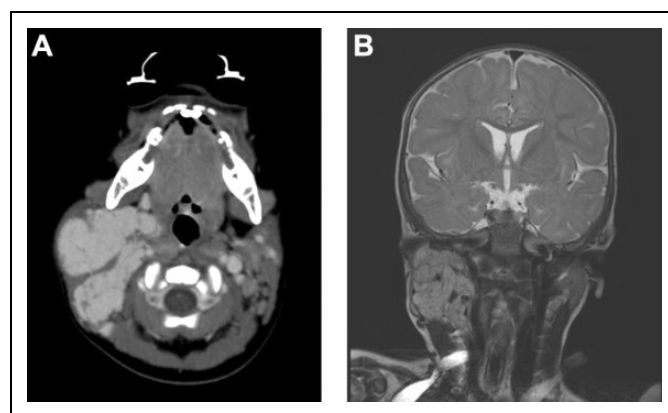

Figure 1. 2012: Axial computed tomography (CT) scan with contrast (A) and coronal T2 magnetic resonance (MR) image (B) showing a cervicofacial hemangioma on the right.

¹ Department of Otolaryngology—Head and Neck Surgery, Centro Hospitalar do Porto, Porto, Portugal

Corresponding Author:

Mariline Santos, MD, Department of ENT, Centro Hospitalar do Porto, Largo do Prof. Abel Salazar, 4099-001 Porto, Portugal.

Email: marilinesantos2910@gmail.com

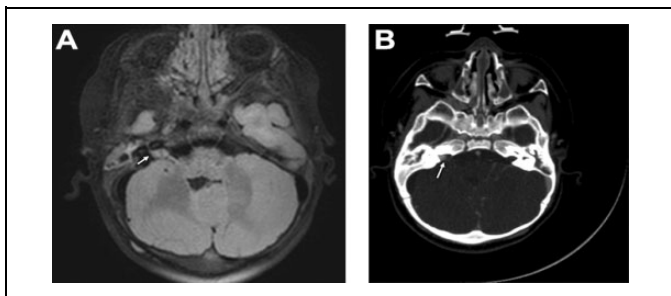

Figure 2. 2012: Axial T2 FLAIR magnetic resonance (MR) image (A) and axial computed tomography (CT) scan with contrast (B) showing an enhancing mass within the right internal auditory canal consistent with hemangioma.



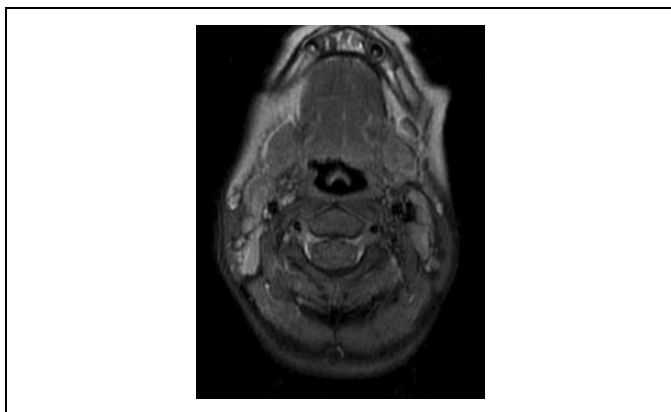

Figure 3. 2016: Axial T1 magnetic resonance (MR) image with contrast showing significant regression of the cervicofacial hemangioma.

mode of therapy.⁴ Because of the rarity of PHACES syndrome, otolaryngologists are often faced with a diagnostic challenge. It is important to understand its fundamental elements and how they affect the patients seen in our field.

Declaration of Conflicting Interests

The author(s) declared no potential conflicts of interest with respect to the research, authorship, and/or publication of this article.

Funding

The author(s) received no financial support for the research, authorship, and/or publication of this article.

References

1. Metry DW, Haggstrom AN, Drolet BA, et al. A prospective study of PHACE syndrome in infantile hemangiomas: demographic features, clinical findings, and complications. *Am J Med Genet A*. 2006;140(9):975–986.
2. Emily FR, Eunice YC, Scott CM, Jonathan AP. PHACES syndrome: otolaryngic considerations in recognition and management. *Int J Pediatr Otorhinolaryngol*. 2009;73(2):281–288.
3. Hyung JS, Dae KS, Soo WL, et al. A case of unilateral sensorineural hearing loss caused by a venous malformation of the internal auditory canal. *Int J Pediatr Otorhinolaryngol*. 2007;71(9):1479–1483.
4. Garner TB, Curling O, David LK, Laster DW. The natural history of intracranial venous angiomas. *J Neurosurg*. 1991;75(5):715–722.